Support for dry and eczema skin in infants

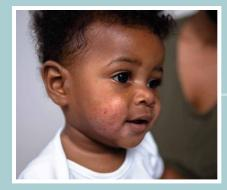

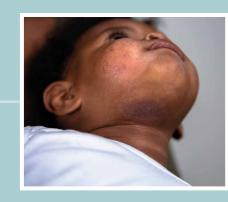

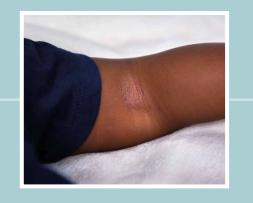





In dark brown and black skin tones,

dry and eczema skin can look:

- Dark purple or grey
- Higher risk of post-inflammatory dyspigmentation

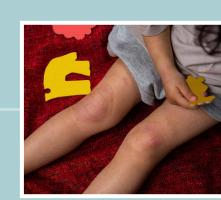

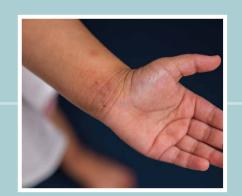

In **light brown** and **olive** skin tones, dry and eczema skin can look:

- Dark red/brown
- Discoid (circular) or follicular (around hair follicles) patterns may be more common



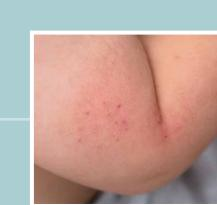

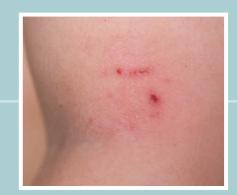

In **white** and **paler** skin tones, dry and eczema skin can look:

- Red
- Inflamed





Eczema prevalence in children in London aged 3-11 years

Clinical trials have shown that eczema is more common in children from Black Caribbean backgrounds compared to those from Caucasian background.

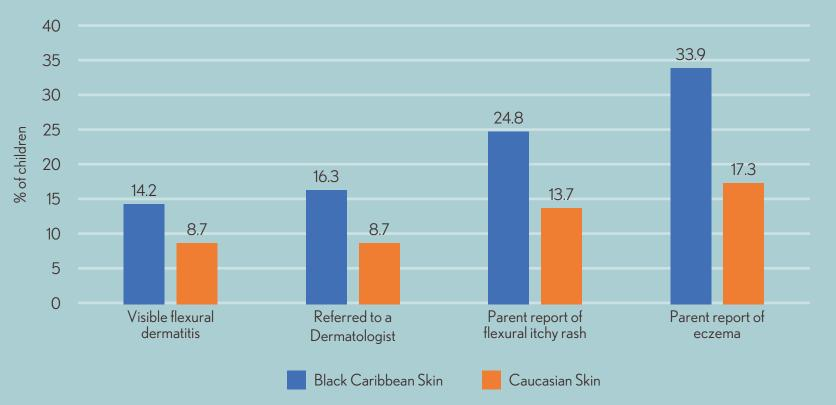

References:

Kaufman BP, Guttman-Yassky E, and Alexis AF Atopic dermatitis in diverse racial and ethnic groups—Variations in epidemiology, genetics, clinical presentation and treatment Experimental Dermatology 2018;27:340-357 Williams HC, Pembroke AC, Forsdyke H et al London-born black caribbean children are at increased risk of atopic dermatitis Journal of the American Academy of Dermatology 1995;32:212-217 NICE Atopic eczema in under 12s: Diagnosis and management Available at https://www.nice.org.uk/guidance/cg57/resources/atopic-eczema-in-under-12s-diagnosis-and-management-pdf-975512529349 Accessed February 2021



